

TSH ED CEME

Investigation of the week: Wednesday 4th October 2017

37 year old woman present with 6 days history of rectal pain. Known haemorrhoids

1. What abnormalities do you see on this coronal view of abdo CT?



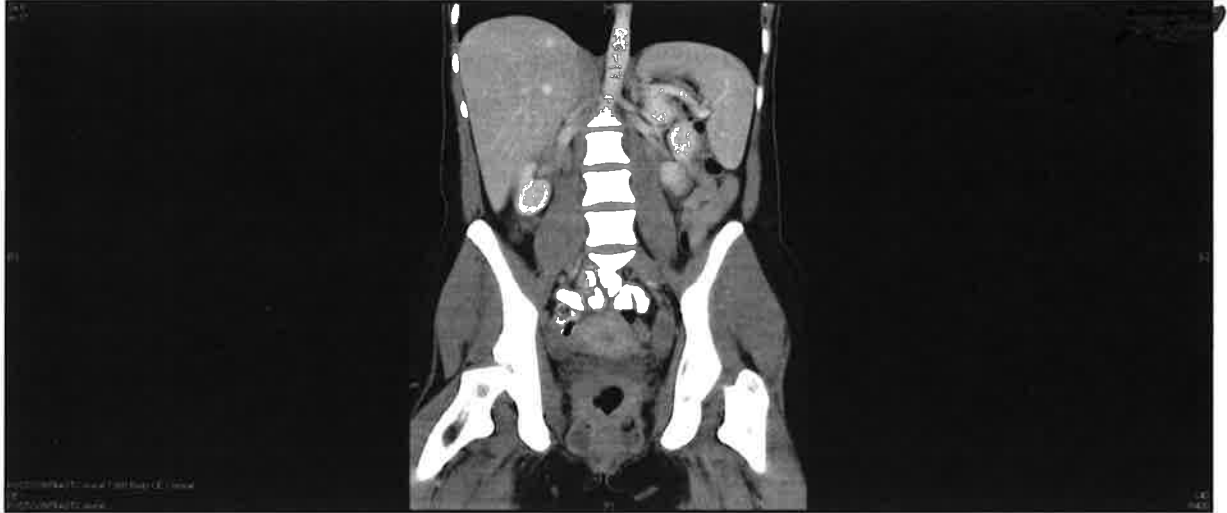

2. What are the risk factors for this condition?

3. Outline your management

4. What are the complications?