Investigation of the Week – 23 May 2018

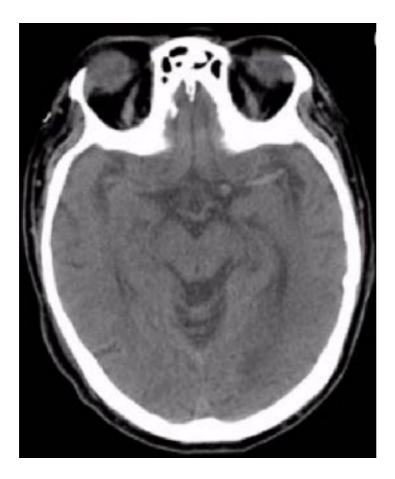

- 1. What is the most significant finding on this non-contrast brain CT?
- 2. What does this finding indicate?
- 3. What findings would you expect to see on physical examination?
- 4. What are 2 treatment options?